Marquette University

[e-Publications@Marquette](https://epublications.marquette.edu/)

[Biomedical Engineering Faculty Research and](https://epublications.marquette.edu/bioengin_fac)

Biomedical Engineering, Department of

2018

Opioids Delay Healing of Spinal Fusion: A Rabbit Posterolateral Lumbar Fusion Model

Nikhil Jain The Ohio State University

Khaled Himed The Ohio State University

Jeffrey M. Toth Marquette University, jeffrey.toth@marquette.edu

Karen C. Briley The Ohio State University

Frank M. Phillips Rush University

See next page for additional authors

Follow this and additional works at: [https://epublications.marquette.edu/bioengin_fac](https://epublications.marquette.edu/bioengin_fac?utm_source=epublications.marquette.edu%2Fbioengin_fac%2F504&utm_medium=PDF&utm_campaign=PDFCoverPages)

Part of the [Biomedical Engineering and Bioengineering Commons](https://network.bepress.com/hgg/discipline/229?utm_source=epublications.marquette.edu%2Fbioengin_fac%2F504&utm_medium=PDF&utm_campaign=PDFCoverPages)

Recommended Citation

Jain, Nikhil; Himed, Khaled; Toth, Jeffrey M.; Briley, Karen C.; Phillips, Frank M.; and Khan, Safdar N., "Opioids Delay Healing of Spinal Fusion: A Rabbit Posterolateral Lumbar Fusion Model" (2018). Biomedical Engineering Faculty Research and Publications. 504. [https://epublications.marquette.edu/bioengin_fac/504](https://epublications.marquette.edu/bioengin_fac/504?utm_source=epublications.marquette.edu%2Fbioengin_fac%2F504&utm_medium=PDF&utm_campaign=PDFCoverPages)

Authors

Nikhil Jain, Khaled Himed, Jeffrey M. Toth, Karen C. Briley, Frank M. Phillips, and Safdar N. Khan

Marquette University

e-Publications@Marquette

Biomedical Engineering Faculty Research and Publications/College of Engineering

This paper is NOT THE PUBLISHED VERSION; but the author's final, peer-reviewed manuscript. The published version may be accessed by following the link in the citation below.

The Spine Journal, Vol. 18, No. 9 (September, 2018): 1659-1668. DOI. This article is © Elsevier and permission has been granted for this version to appear in e-Publications@Marquette. Elsevier does not grant permission for this article to be further copied/distributed or hosted elsewhere without the express permission from Elsevier.

Contents

Opioids delay healing of spinal fusion: a rabbit posterolateral lumbar fusion model

Nikhil Jain

Department of Orthopaedics, The Ohio State University Wexner Medical Center, Columbus, OH

Khaled Himed

The Ohio State University School of Medicine, Columbus, OH

Jeffrey M. Toth

Department of Orthopaedics, Medical College of Wisconsin, Milwaukee, WI

Karen C. Briley

Department of Radiology, Wright Center for Innovation and Biomedical Imaging, The Ohio State University Wexner Medical Center, Columbus, OH

Frank M. Phillips

Midwest Orthopaedics at Rush, Rush University Medical Center, Chicago, IL

Safdar N. Kahn

Department of Orthopaedics, The Ohio State University Wexner Medical Center, Columbus, OH

Abstract

Background Context

[Opioid](https://www.sciencedirect.com/topics/medicine-and-dentistry/opioid) use is prevalent in the management of pre- and [postoperative pain](https://www.sciencedirect.com/topics/medicine-and-dentistry/postoperative-pain) in patients undergoing spinal [fusion.](https://www.sciencedirect.com/topics/medicine-and-dentistry/spinal-fusion) There is evidence that opioids downregulate [osteoblasts](https://www.sciencedirect.com/topics/medicine-and-dentistry/osteoblast) [in vitro,](https://www.sciencedirect.com/topics/medicine-and-dentistry/in-vitro) and a previous study found that morphine delays the maturation and remodeling of [callus](https://www.sciencedirect.com/topics/medicine-and-dentistry/callus) in a rat femur fracture model. However, the effect of opioids on healing of spinal fusion has not been investigated before. Isolating the effect of opioid exposure in humans would be limited by the numerous confounding factors that affect fusion healing. Therefore, we have used a well-established [rabbit model](https://www.sciencedirect.com/topics/medicine-and-dentistry/rabbit-model) to study the process of spinal fusion healing that closely mimics humans.

Purpose

The objective of this work was to study the effect of systemic opioids on the process of healing of spinal fusion in a rabbit posterolateral spinal fusion model.

Study Design/Setting

This is a preclinical animal study.

Materials and Methods

Twenty-four adult New Zealand white rabbits were studied in two groups after approval from the Institutional Animal Care and Use Committee (IACUC). The opioid group (n=12) received 4 weeks' preoperative and 6 weeks' postoperativ[e transdermal](https://www.sciencedirect.com/topics/medicine-and-dentistry/transdermal) fentanyl. Serum fentanyl levels were measured just before surgery and 4 weeks postoperatively to ensure adequate levels. The control group (n=12) received only [perioperative](https://www.sciencedirect.com/topics/medicine-and-dentistry/perioperative) pain control as necessary. All animals underwent a bilateral L5–L6 posterolateral spinal fusion using *iliac crest* autograft. Animals were euthanized at the 6-week postoperative time point, and assessment of fusion was done by manual [palpation,](https://www.sciencedirect.com/topics/medicine-and-dentistry/palpation) plain [radiographs,](https://www.sciencedirect.com/topics/medicine-and-dentistry/radiography) microcomputed [tomography](https://www.sciencedirect.com/topics/medicine-and-dentistry/tomography) (microCT), and histology.

Results

Twelve animals in the control group and 11 animals in the opioid group were available for analysis at the end of 6 weeks. The fusion scores on manual palpation, radiographs, and [microCT](https://www.sciencedirect.com/topics/medicine-and-dentistry/x-ray-microtomography) were not statistically different. Three-dimensional microCT [morphometry](https://www.sciencedirect.com/topics/medicine-and-dentistry/morphometrics) found that the fusion mass in the opioid group had a lower bone volume ($p=.09$), a lowe[r trabecular](https://www.sciencedirect.com/topics/medicine-and-dentistry/trabecula) number ($p=.02$), and a higher trabecular separation (p=.02) compared with the control group. Histologic analysis found areas of incorporation of autograft and unincorporated graft fragments in both groups. In the control group, there was remodeling of de novo woven bone to lamellar organization with incorporation of [osteocytes,](https://www.sciencedirect.com/topics/medicine-and-dentistry/osteocyte) formation of mature marrow, and relative paucity of hypertrophied osteoblasts lining new bone. Sections from the opioid group showed formation of de novo woven bone, and hypertrophied osteoblasts were seen lining the new bone. There were no sections showing lamellar organization and development of mature marrow elements in the opioid group. Less dense trabeculae on microCT correlated with histologic findings of relatively immature fusion mass in the opioid group.

Conclusions

Systemic opioids led to an inferior quality fusion mass with delay in maturation and remodeling at 6 weeks in this rabbit spinal fusion model. These preliminary results lay the foundation for further research to investigate underlyin[g cellular mechanisms,](https://www.sciencedirect.com/topics/medicine-and-dentistry/cellular-mechanism) the temporal fusion process, and the doseduration relationship of opioids responsible for our findings.

Keywords

Animal; Biology; Bone; Fusion; Healing; MicroCT; Narcotics; Opioids; Rabbit; Spine

Introduction

[Opioid](https://www.sciencedirect.com/topics/medicine-and-dentistry/opioid) prescription for chronic back pain has risen at an enormous rate in the United States.^{1[2](https://www.sciencedirect.com/science/article/pii/S1529943018301669?via%3Dihub#bib0015)} In patients with persistent and unrelieved symptoms of degenerative spine pathology[, spinal fusion](https://www.sciencedirect.com/topics/medicine-and-dentistry/spinal-fusion) is an effective procedure for appropriately selected patients.^{[3,](https://www.sciencedirect.com/science/article/pii/S1529943018301669?via%3Dihub#bib0020)[4,](https://www.sciencedirect.com/science/article/pii/S1529943018301669?via%3Dihub#bib0025)[5,](https://www.sciencedirect.com/science/article/pii/S1529943018301669?via%3Dihub#bib0030)[6,](https://www.sciencedirect.com/science/article/pii/S1529943018301669?via%3Dihub#bib0035)[7,](https://www.sciencedirect.com/science/article/pii/S1529943018301669?via%3Dihub#bib0040)[8,](https://www.sciencedirect.com/science/article/pii/S1529943018301669?via%3Dihub#bib0045)[9,](https://www.sciencedirect.com/science/article/pii/S1529943018301669?via%3Dihub#bib0050)[10](https://www.sciencedirect.com/science/article/pii/S1529943018301669?via%3Dihub#bib0055)} Consequently, up to 55% of patients are on chronic opioid therapy before an indication for spinal fusion and often continue to use opioids for [postoperative pain](https://www.sciencedirect.com/topics/medicine-and-dentistry/postoperative-pain) during the healing of fusion.^{[1,](https://www.sciencedirect.com/science/article/pii/S1529943018301669?via%3Dihub#bib0010)[11,](https://www.sciencedirect.com/science/article/pii/S1529943018301669?via%3Dihub#bib0060)[12,](https://www.sciencedirect.com/science/article/pii/S1529943018301669?via%3Dihub#bib0065)[13,](https://www.sciencedirect.com/science/article/pii/S1529943018301669?via%3Dihub#bib0070)[14](https://www.sciencedirect.com/science/article/pii/S1529943018301669?via%3Dihub#bib0075)}

Failure of fusion healing remains a concern after spinal fusion as it can result in poor clinical outcome, need for revision surgery, and additional **health-care costs.^{[15,](https://www.sciencedirect.com/science/article/pii/S1529943018301669?via%3Dihub#bib0080)15,[17,](https://www.sciencedirect.com/science/article/pii/S1529943018301669?via%3Dihub#bib0090)[18](https://www.sciencedirect.com/science/article/pii/S1529943018301669?via%3Dihub#bib0095)[,19](https://www.sciencedirect.com/science/article/pii/S1529943018301669?via%3Dihub#bib0100)</mark> Factors such as smoking**,} [osteoporosis,](https://www.sciencedirect.com/topics/medicine-and-dentistry/osteoporosis) obesity[, diabetes,](https://www.sciencedirect.com/topics/medicine-and-dentistry/diabetes) number of levels treated, use of instrumentation or interbody grafts, and [surgical approach](https://www.sciencedirect.com/topics/medicine-and-dentistry/surgical-approach) have been shown to influence fusion rates.^{[20,](https://www.sciencedirect.com/science/article/pii/S1529943018301669?via%3Dihub#bib0105)[21,](https://www.sciencedirect.com/science/article/pii/S1529943018301669?via%3Dihub#bib0110)[22,](https://www.sciencedirect.com/science/article/pii/S1529943018301669?via%3Dihub#bib0115)[23,](https://www.sciencedirect.com/science/article/pii/S1529943018301669?via%3Dihub#bib0120)[24,](https://www.sciencedirect.com/science/article/pii/S1529943018301669?via%3Dihub#bib0125)[25,](https://www.sciencedirect.com/science/article/pii/S1529943018301669?via%3Dihub#bib0130)[26,](https://www.sciencedirect.com/science/article/pii/S1529943018301669?via%3Dihub#bib0135)[27,](https://www.sciencedirect.com/science/article/pii/S1529943018301669?via%3Dihub#bib0140)[28](https://www.sciencedirect.com/science/article/pii/S1529943018301669?via%3Dihub#bib0145)} Whereas extensive preclinical and clinical studies have analyzed the effect of [non-steroidal anti-inflammatory drugs](https://www.sciencedirect.com/topics/medicine-and-dentistry/nonsteroidal-anti-inflammatory-drug) (NSAIDs) on spinal fusion,^{[29](https://www.sciencedirect.com/science/article/pii/S1529943018301669?via%3Dihub#bib0150)} the effect of opioids has not been studied to date. The scientific rationale behind exploring the role of opioids is that they have been shown to have an inhibitory effect on [osteoblasts](https://www.sciencedirect.com/topics/medicine-and-dentistry/osteoblast) [in vitro,](https://www.sciencedirect.com/topics/medicine-and-dentistry/in-vitro)^{[30](https://www.sciencedirect.com/science/article/pii/S1529943018301669?via%3Dihub#bib0155)} and chronic opioid use leads to suppression of hypothalamic-pituitary-gonadal axis resulting in osteoporosis.^{[31,](https://www.sciencedirect.com/science/article/pii/S1529943018301669?via%3Dihub#bib0160)[32,](https://www.sciencedirect.com/science/article/pii/S1529943018301669?via%3Dihub#bib0165)[33,](https://www.sciencedirect.com/science/article/pii/S1529943018301669?via%3Dihub#bib0170)[34,](https://www.sciencedirect.com/science/article/pii/S1529943018301669?via%3Dihub#bib0175)[35,](https://www.sciencedirect.com/science/article/pii/S1529943018301669?via%3Dihub#bib0180)[36,](https://www.sciencedirect.com/science/article/pii/S1529943018301669?via%3Dihub#bib0185)[37,](https://www.sciencedirect.com/science/article/pii/S1529943018301669?via%3Dihub#bib0190)[38,](https://www.sciencedirect.com/science/article/pii/S1529943018301669?via%3Dihub#bib0195)[39,](https://www.sciencedirect.com/science/article/pii/S1529943018301669?via%3Dihub#bib0200)[40,](https://www.sciencedirect.com/science/article/pii/S1529943018301669?via%3Dihub#bib0205)[41,](https://www.sciencedirect.com/science/article/pii/S1529943018301669?via%3Dihub#bib0210)[42,](https://www.sciencedirect.com/science/article/pii/S1529943018301669?via%3Dihub#bib0215)[43,](https://www.sciencedirect.com/science/article/pii/S1529943018301669?via%3Dihub#bib0220)[44,](https://www.sciencedirect.com/science/article/pii/S1529943018301669?via%3Dihub#bib0225)[45,](https://www.sciencedirect.com/science/article/pii/S1529943018301669?via%3Dihub#bib0230)[46,](https://www.sciencedirect.com/science/article/pii/S1529943018301669?via%3Dihub#bib0235)[47](https://www.sciencedirect.com/science/article/pii/S1529943018301669?via%3Dihub#bib0240)} One previous study found that morphine delays the maturation and remodeling o[f callus](https://www.sciencedirect.com/topics/medicine-and-dentistry/callus) in a rat femur fracture model.^{[48](https://www.sciencedirect.com/science/article/pii/S1529943018301669?via%3Dihub#bib0245)} Reproducing these findings in humans would be limited by the numerous confounding factors that affect fusion healing. Therefore, we have used a well-established [rabbit model](https://www.sciencedirect.com/topics/medicine-and-dentistry/rabbit-model) to study the process of spinal fusion healing that closely mimics that in humans.^{[49,](https://www.sciencedirect.com/science/article/pii/S1529943018301669?via%3Dihub#bib0250)[50,](https://www.sciencedirect.com/science/article/pii/S1529943018301669?via%3Dihub#bib0255)[51,](https://www.sciencedirect.com/science/article/pii/S1529943018301669?via%3Dihub#bib0260)[52](https://www.sciencedirect.com/science/article/pii/S1529943018301669?via%3Dihub#bib0265)}

Given the widespread use of opioids in patients undergoing spinal fusion, identification of opioid use as a contributor to poor fusion healing will have important implications for providers and patients regarding pain management strategies. The primary objective of our study was to investigate the effect of systemic opioids on healing of spinal fusion in a rabbit posterolateral spinal fusion model.

Materials and methods

Animals

All procedures performed in the study were carried out after approval from the Institutional Animal Care and Use Committee (IACUC). Sample size estimation was done a priori at alpha=0.05 and 80% power to detect a 0.5-unit difference in fusion score between two groups. This estimated 20 animals and we studied 24 to account for [attrition](https://www.sciencedirect.com/topics/medicine-and-dentistry/attrition-dental) caused by death or exclusion of animals. Adult (1 year), male, 4.0- to 5.0-kg New Zealand white rabbits (*Oryctolagus* sp.) (Charles River Laboratories, Wilmington, MA, USA) were randomly assigned to control and **opioid** groups of 12 animals each.

Opioid group (n=12)

The animals receive[d transdermal](https://www.sciencedirect.com/topics/medicine-and-dentistry/transdermal) fentanyl 4 weeks preoperatively and 6 weeks postoperatively. A 25 µg/h fentanyl patch (Duragesic; Janssen Pharmaceuticals, Inc, Titusville, NJ, USA) was placed over the central auricular artery and changed every 72 hours for the study duration. Such a protocol has been shown to achieve a range of plasma fentanyl concentration (0.5–2.0 ng/mL) considered [analgesic](https://www.sciencedirect.com/topics/medicine-and-dentistry/analgesic) in humans.^{[53](https://www.sciencedirect.com/science/article/pii/S1529943018301669?via%3Dihub#bib0270)} Serum fentanyl levels were measured on the day of surgery before incision and at 4 weeks postoperatively to ensure the presence of fentanyl in this group. High-performance liquid chromatography-tandem mass spectrometry method was used to quantify serum fentanyl levels

(Thermo Accela [UHPLC](https://www.sciencedirect.com/topics/medicine-and-dentistry/high-performance-liquid-chromatography) System with PAL autosampler and [TSQ](https://www.sciencedirect.com/topics/medicine-and-dentistry/tsq) Discovery mass spectrometer; Thermo Fischer Scientific, Waltham, MA, USA).

Control group (n=12)

The animals in the control group receive[d perioperative](https://www.sciencedirect.com/topics/medicine-and-dentistry/perioperative) pain control consisting of a single fentanyl patch and NSAIDs for 3–5 days as required.

Surgical procedure

All animals underwent a bilateral L5–L6 posterolateral, intertransverse fusion with autologous [iliac crest](https://www.sciencedirect.com/topics/medicine-and-dentistry/pelvis) bone as previously described.^{[49,](https://www.sciencedirect.com/science/article/pii/S1529943018301669?via%3Dihub#bib0250)[52](https://www.sciencedirect.com/science/article/pii/S1529943018301669?via%3Dihub#bib0265)} Through a dorsal midline skin incision and paramedian fascial incisions, the intermuscular plane between the multifidus and longissimus muscle was developed to expose the transverse process at L5 and L6 bilaterally. The transverse processes were decorticated, and morselized [bone graft](https://www.sciencedirect.com/topics/medicine-and-dentistry/bone-grafting) harvested from both iliac crests (1.0–1.1 g from each side) was laid over the intertransverse membrane. Morselized bone graft from each iliac crest was weighed on a high-precision scale in a sterile fashion before being laid down to ensure uniformity. Watertight closure of th[e fascia](https://www.sciencedirect.com/topics/medicine-and-dentistry/fascia) was done with 3-0 Vicryl (Ethicon US, LLC, Bridgewater, NJ, USA), and subcuticular skin closure was done with 3-0 [Monocryl](https://www.sciencedirect.com/topics/medicine-and-dentistry/monocryl) (Ethicon US, LLC, Bridgewater, NJ, USA). All animals were placed in individual housing during the postoperative period.

Outcome measures

All animals were euthanized 6 weeks postoperatively by lethal injection of intravenous pentobarbital (Euthasol; Le Vet Pharma BV, The Netherlands). Six weeks has been found adequate to study fusion healing in a rabbit intertransvers[e spinal fusion](https://www.sciencedirect.com/topics/medicine-and-dentistry/spinal-fusion) model using autograft.^{[50,](https://www.sciencedirect.com/science/article/pii/S1529943018301669?via%3Dihub#bib0255)[52](https://www.sciencedirect.com/science/article/pii/S1529943018301669?via%3Dihub#bib0265)} The lumbar vertebral column from L1 to the sacroiliac joint was harvested en bloc, taking care not to disrupt the fusion mass. Fusion was assessed by manual [palpation,](https://www.sciencedirect.com/topics/medicine-and-dentistry/palpation) plain [radiographs,](https://www.sciencedirect.com/topics/medicine-and-dentistry/radiography) microcomputed [tomography](https://www.sciencedirect.com/topics/medicine-and-dentistry/tomography) (microCT), and histology.

Manual palpation

Motion testing by a previously described protocol⁵⁴ was done at L5–L6 and the scores were compared with adjacent unfused segments. Fusion at L5–L6 was scored as 0, similar motion to adjacent unfused segments; 1, reduced motion but not rigid; and 2, rigid with no motion. A score of 0 or 1 was considered as not fused, and a score of 2 was considered as definite fusion.

Radiographs

Anteroposterior plain radiographs (Faxitron A43855A, Hewlett-Packard, Palo Alto, CA, USA) were evaluated blindly by two spine surgeons according to a grading scale described previously.^{[55](https://www.sciencedirect.com/science/article/pii/S1529943018301669?via%3Dihub#bib0280)} Fusion was scored as 4, intertransverse [bone mass](https://www.sciencedirect.com/topics/medicine-and-dentistry/bone-mass) present bilaterally without lucency; 3, bone mass bilaterally with lucency on one side; 2, bone mass bilaterally with bilateral lucencies; 1, bone mass only on one side; and 0, no bone mass on either side. Definite fusion was considered present in specimens who had a score of 3 or 4. A score of ≤2 was taken as not fused.

MicroCT

Microcomputed tomography was performed using a GE eXplore system (GE Healthcare, London, Ontario, Canada). The image acquisition parameters were as follows: power=80 kV, current=450 µA, exposure time=400 ms, pixel size=45 µm, number of excitations=2, and angle of increment 0.4. All

images were reconstructed a[s Digital Imaging and Communications in Medicine](https://www.sciencedirect.com/topics/medicine-and-dentistry/dicom) using the GE eXplore software (GE Healthcare). Two- and three-dimensional analyses were performed using the commercially available Bruker Skyscan [microCT](https://www.sciencedirect.com/topics/medicine-and-dentistry/x-ray-microtomography) software (Bruker microCT, Kontich, Belgium). Additional details on microCT methodology can be found in Supplementary Appendix SA1. Three-dimensional reconstructed microCT images were graded for fusion in a blinded fashion using the same score used for plain radiographs. Microcomputed tomography scanning is used extensively and is considered the gold standard for the assessment of bone microarchitecture and density.^{[56,](https://www.sciencedirect.com/science/article/pii/S1529943018301669?via%3Dihub#bib0285)[57,](https://www.sciencedirect.com/science/article/pii/S1529943018301669?via%3Dihub#bib0290)[58,](https://www.sciencedirect.com/science/article/pii/S1529943018301669?via%3Dihub#bib0295)[59,](https://www.sciencedirect.com/science/article/pii/S1529943018301669?via%3Dihub#bib0300)[60,](https://www.sciencedirect.com/science/article/pii/S1529943018301669?via%3Dihub#bib0305)[61,](https://www.sciencedirect.com/science/article/pii/S1529943018301669?via%3Dihub#bib0310)[62](https://www.sciencedirect.com/science/article/pii/S1529943018301669?via%3Dihub#bib0315)} The following threedimensional [morphometric](https://www.sciencedirect.com/topics/medicine-and-dentistry/morphometrics) parameters were calculated from the developing fusion mass and compared between study groups: bone volume, [trabecular](https://www.sciencedirect.com/topics/medicine-and-dentistry/trabecula) thickness, trabecular separation, trabecular number, and [bone mineral density.](https://www.sciencedirect.com/topics/medicine-and-dentistry/bone-mineral-density)

Histology

Lumbosacral spine specimens were fixed in 10% neutral-buffered formalin for 72 hours at room temperature. Specimens were cut to isolate the operated L5–L6 segment, after which they were decalcified (Surgipath Decalcifier 1; Leica Biosystems Inc, Buffalo Grove, IL, USA). Colored dyes were used to identify the right and the left sides. Five-millimeter sections were trimmed medially, centrally, and laterally from the fusion mass on both sides, which subsequently underwent paraffin embedding. Four-micrometer tissue sections were prepared using an automated [microtome](https://www.sciencedirect.com/topics/medicine-and-dentistry/microtome) (Leica RM2255, Leica Biosystems Inc) and were placed on electrostatically coated microscope slides. The sections were stained with Mallor[y aniline blue](https://www.sciencedirect.com/topics/medicine-and-dentistry/water-blue) connective tissue stain and were examined unde[r light microscopy.](https://www.sciencedirect.com/topics/medicine-and-dentistry/light-microscopy) The sections were evaluated without the knowledge of the groups (ie, blinded) to describe the process of new bone formation.

Statistical analysis

The presence or the absence of fusion on manual palpation, radiographs, and microCT has been expressed as number and percentage. Fusion was recorded as definite only when both blinded observers scored a fusion. Quantitative manual palpation score, radiographic fusion score, and microCT parameters were compared by the Student *t* test and interpreted at a significance level of p<.05.

Results

Twelve animals in the control group and 11 animals in the [opioid](https://www.sciencedirect.com/topics/medicine-and-dentistry/opioid) group were available for analysis at the end of 6 weeks. All animals tolerated the surgery well and were mobile in the postoperative period. One animal in the opioid group was removed prematurely because of a progressive weight loss of >20% despite nutritional augmentation. One animal in the control group developed a superficia[l skin abscess](https://www.sciencedirect.com/topics/medicine-and-dentistry/abscess) in the interscapular region away from the [surgical site](https://www.sciencedirect.com/topics/medicine-and-dentistry/surgical-sites) and was treated successfully wit[h antibiotics.](https://www.sciencedirect.com/topics/medicine-and-dentistry/antibiotics)

Serum fentanyl levels

The mean serum fentanyl level in the opioid group a[t preoperative assessment](https://www.sciencedirect.com/topics/medicine-and-dentistry/preoperative-assessment) (before skin incision) was 2.73±0.24 ng/mL. At 4 weeks postoperatively, the mean level was 1.58±0.71 ng/mL.

Assessment of fusion

On manua[l palpation,](https://www.sciencedirect.com/topics/medicine-and-dentistry/palpation) 9 of the 12 specimens (75%) in the control group and 8 of the 11 specimens (72.7%) in the opioid group were scored as fused (score of 2). The remaining three specimens in each group were scored as 1 (reduced motion but not rigid). Plain [radiographs](https://www.sciencedirect.com/topics/medicine-and-dentistry/radiography) were scored as fused in 8 of the 12 specimens (66.7%) in the control group and in 7 of the 11 specimens (63.6%) in the opioid group

[\(Fig.](https://www.sciencedirect.com/science/article/pii/S1529943018301669?via%3Dihub#f0010) 1). Three-dimensional reconstructed [microCT](https://www.sciencedirect.com/topics/medicine-and-dentistry/x-ray-microtomography) images were determined as fused in 7 of the 12 specimens (58.3%) in the control group and in 7 of the 11 specimens (63.6%) in the opioid group (Fig. 2, Fig. 3). The mean fusion scores were not significantly different between the opioid and the control groups [\(Fig.](https://www.sciencedirect.com/science/article/pii/S1529943018301669?via%3Dihub#f0025) 4).

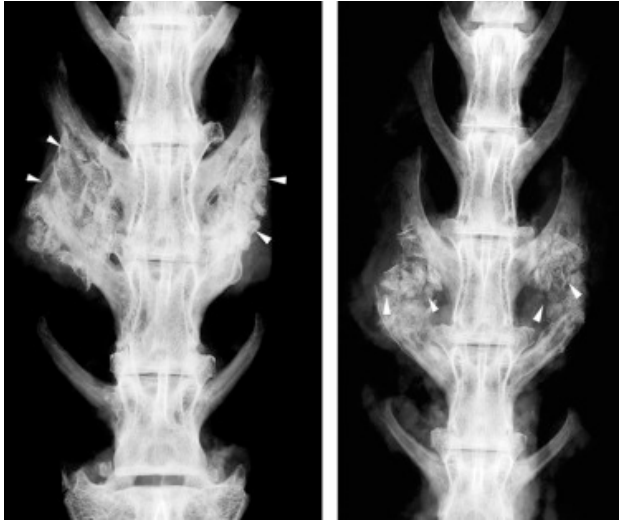

Fig. 1. Representative anteroposterior plai[n radiographs](https://www.sciencedirect.com/topics/medicine-and-dentistry/radiography) of rabbi[t lumbar spine](https://www.sciencedirect.com/topics/medicine-and-dentistry/lumbar-spine) specimen. (Left) Bridging fusion mass seen with no lucency (fusion score of 4). (Right) Fusion mass seen with bilateral lucency (white arrowheads) (fusion score of 2).

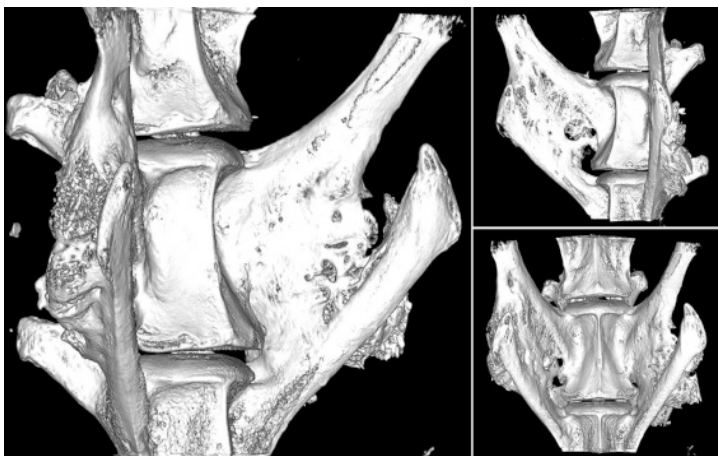

Fig. 2. Representative three-dimensional reconstructed [microCT](https://www.sciencedirect.com/topics/medicine-and-dentistry/x-ray-microtomography) scan of rabbi[t lumbar spine](https://www.sciencedirect.com/topics/medicine-and-dentistry/lumbar-spine) specimen showing bilateral bridging fusion with no lucency (fusion score of 4): left oblique view (Left), right oblique view (Top Right); anteroposterior view (Bottom Right). microCT, microcomputed [tomography.](https://www.sciencedirect.com/topics/medicine-and-dentistry/tomography)

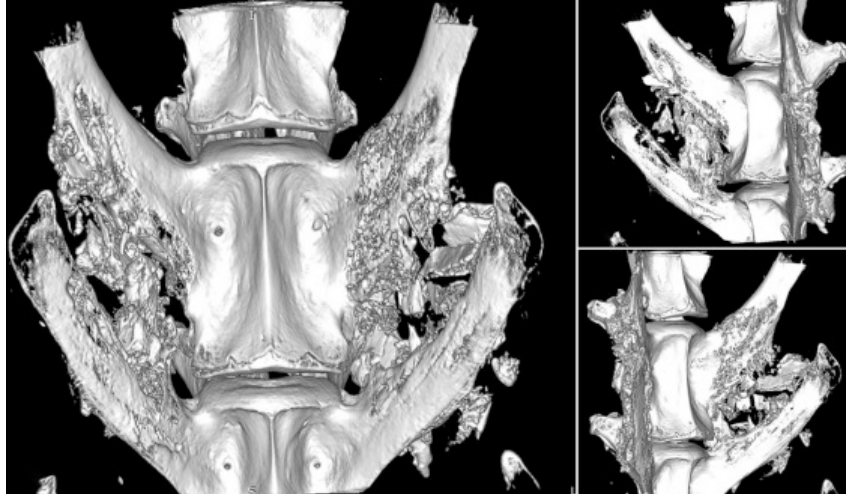

Fig. 3. Representative three-dimensional reconstructed [microCT](https://www.sciencedirect.com/topics/medicine-and-dentistry/x-ray-microtomography) scan of rabbi[t lumbar spine](https://www.sciencedirect.com/topics/medicine-and-dentistry/lumbar-spine) specimen showing bilateral fusion mass with lucency and unresorbed autograft fragments (fusion score of 2): anteroposterior view (Left); right oblique view (Top Right); left oblique view (Bottom right). microCT, microcomputed [tomography.](https://www.sciencedirect.com/topics/medicine-and-dentistry/tomography)

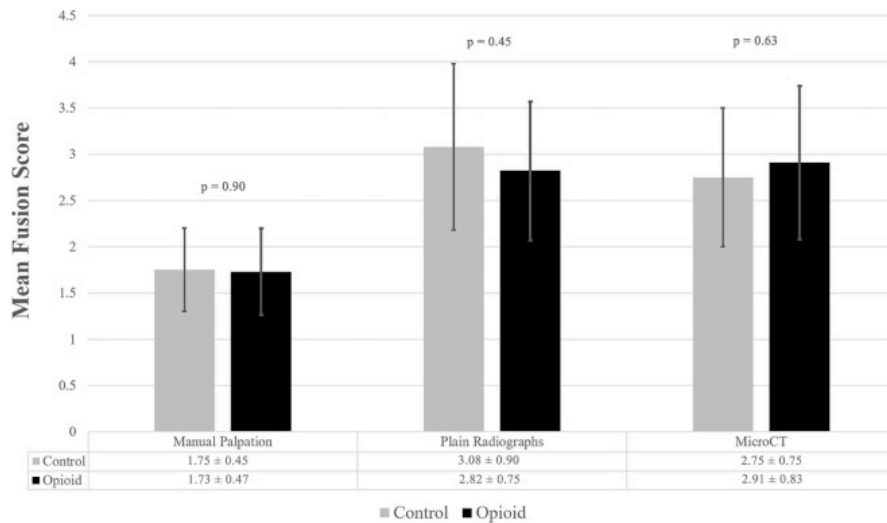

Fig. 4. Mean fusion score on manua[l palpation,](https://www.sciencedirect.com/topics/medicine-and-dentistry/palpation) plain [radiographs,](https://www.sciencedirect.com/topics/medicine-and-dentistry/radiography) and [microCT](https://www.sciencedirect.com/topics/medicine-and-dentistry/x-ray-microtomography) analysis between control (n=12) and **opioid** (n=11) rabbit groups. microCT, microcomputed **tomography**.

Microcompute[d tomography](https://www.sciencedirect.com/topics/medicine-and-dentistry/tomography) analysis showed that the mean bone volume of the fusion mass was lower in the opioid group (679±122 mm³) than in the control group (742±125 mm³). Although trending toward significance, the p-value was .09 on statistical comparison. Fusion mass in the opioid group had a lower mean [trabecular](https://www.sciencedirect.com/topics/medicine-and-dentistry/trabecula) number, which was statistically significant ($p=02$) compared with the fusion mass in the control group. Additionally, the mean trabecular separation was higher in the opioid group compared with the control group, which was statistically significant as well ($p=.02$). The mean bone [mineral density](https://www.sciencedirect.com/topics/medicine-and-dentistry/bone-mineral-density) was slightly lower in the opioid group but statistically insignificant [\(Table\)](https://www.sciencedirect.com/science/article/pii/S1529943018301669?via%3Dihub#t0010).

Table. Results of the three-dimensional [morphometric](https://www.sciencedirect.com/topics/medicine-and-dentistry/morphometrics) analysis of intertransverse fusion mass by [microCT](https://www.sciencedirect.com/topics/medicine-and-dentistry/x-ray-microtomography)

* Bilateral measurement of intertransverse fusion mass in each animal.

† Statistically significant.

Histology

Microscopic analysis of fusion in the control and the opioid groups demonstrated new bone formation with incorporation of autograft fragments within the fusion mass. Most of the sections showed 75%– 100% of the fusion mass composed of new bone, and some sections showed up to 20% of cartilage and fibrous tissue [\(Fig. 5\)](https://www.sciencedirect.com/science/article/pii/S1529943018301669?via%3Dihub#f0030). This composition of elements was similar in the control and the opioid groups. The developing fusion mass in both groups consisted mainly of intramembranous ossification and few foci of endochondral ossification. Areas of incorporation of autograft and unincorporated graft fragments were seen in both groups. In the control group, there was remodeling of woven bone to lamellar organization with incorporation o[f osteocytes,](https://www.sciencedirect.com/topics/medicine-and-dentistry/osteocyte) formation of mature marrow, and relative paucity of hypertrophied [osteoblasts](https://www.sciencedirect.com/topics/medicine-and-dentistry/osteoblast) lining new bone [\(Fig. 6\)](https://www.sciencedirect.com/science/article/pii/S1529943018301669?via%3Dihub#f0035). Sections from the opioid group showed formation of woven bone, and hypertrophied osteoblasts were seen lining the new bone. There were no sections showing lamellar organization and development of mature marrow elements in the opioid group [\(Fig. 7\)](https://www.sciencedirect.com/science/article/pii/S1529943018301669?via%3Dihub#f0040). These findings indicate a delay in the remodeling and maturation process of new bone in the opioid group compared with the control group.

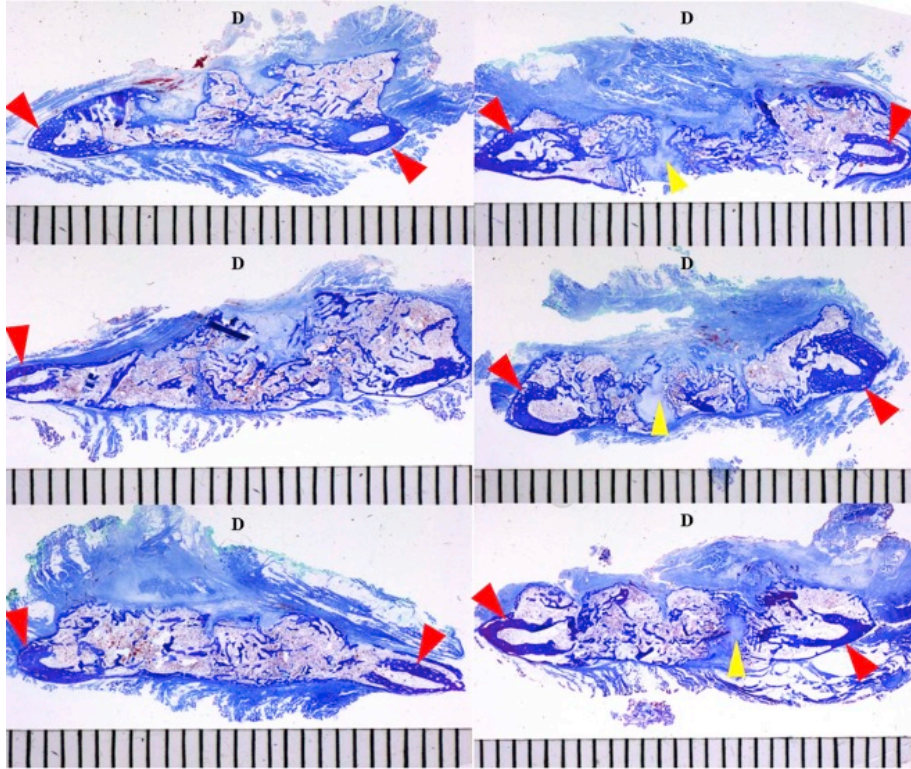

Fig. 5. Micrograph of sagittal intertransverse fusion sections. (Left) One hundred percent bridging bone between adjacent transverse processes (red arrowheads). (Right) Incomplete bridging of bone with intervening cartilage (yellow arrowheads) between adjacent transverse processes (red arrow). Mallor[y aniline blue](https://www.sciencedirect.com/topics/medicine-and-dentistry/water-blue) connective tissue stain, millimeter scale in the field. D, dorsal; [microCT,](https://www.sciencedirect.com/topics/medicine-and-dentistry/x-ray-microtomography) microcompute[d tomography.](https://www.sciencedirect.com/topics/medicine-and-dentistry/tomography)

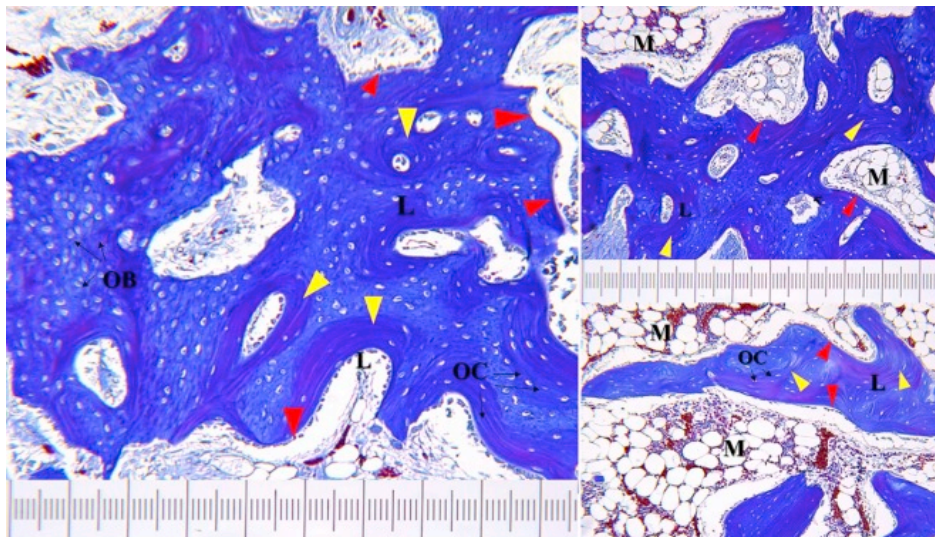

Fig. 6. Representative micrograph of fusion in control group showing W bone undergoing remodeling and maturation of intramembranous W bone. (Left, Top Right, and Bottom right) Lamellar organization of matrix (yellow arrowheads) with incorporated OCs. Small and less dense OBs are seen lining new bone (red arrowheads). Developing M elements. (Left) Area of W bone with haphazard arrangement of incorporated OBs and unorganized matrix can be seen. Compare with smaller and tapered OCs in the organized L matrix. Mallory [aniline blue](https://www.sciencedirect.com/topics/medicine-and-dentistry/water-blue)

connective tissue stain, ×79 magnification, 10 μ m/smallest division scale in the field. OB, [osteoblast;](https://www.sciencedirect.com/topics/medicine-and-dentistry/osteoblast) L, lamellar; OC[, osteocyte;](https://www.sciencedirect.com/topics/medicine-and-dentistry/osteocyte) M, mature marrow; W, woven.

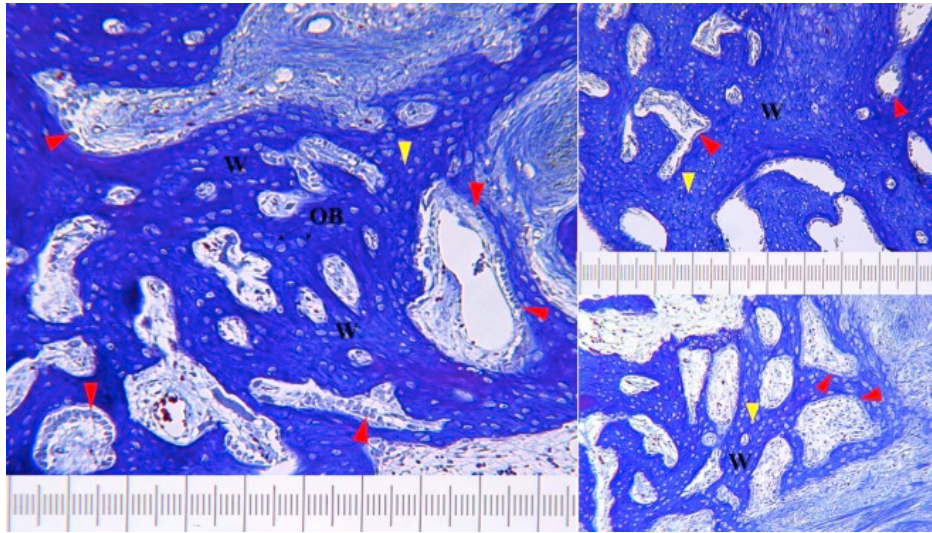

Fig. 7. Representative micrograph of fusion in th[e opioid](https://www.sciencedirect.com/topics/medicine-and-dentistry/opioid) group showing intramembranous W bone. (Left, Top Right, and Bottom right) Woven bone (yellow arrowheads) with haphazard arrangement of incorporated OBs and unorganized matrix can be seen. Hypertrophied and dense OBs seen lining new bone (red arrowheads). Mallory [aniline blue](https://www.sciencedirect.com/topics/medicine-and-dentistry/water-blue) connective tissue stain, ×79 magnification, 10 µm/smallest division scale in the field. W, woven; OB, [osteoblast.](https://www.sciencedirect.com/topics/medicine-and-dentistry/osteoblast)

Discussion

Although many technological advancements in spinal implants, instrumentation, and biologics have reportedly improved the rates of [spinal fusion,](https://www.sciencedirect.com/topics/medicine-and-dentistry/spinal-fusion) these advances come at considerable costs to the health system.^{[63,](https://www.sciencedirect.com/science/article/pii/S1529943018301669?via%3Dihub#bib0320)[64,](https://www.sciencedirect.com/science/article/pii/S1529943018301669?via%3Dihub#bib0325)[65,](https://www.sciencedirect.com/science/article/pii/S1529943018301669?via%3Dihub#bib0330)[66,](https://www.sciencedirect.com/science/article/pii/S1529943018301669?via%3Dihub#bib0335)[67,](https://www.sciencedirect.com/science/article/pii/S1529943018301669?via%3Dihub#bib0340)[68,](https://www.sciencedirect.com/science/article/pii/S1529943018301669?via%3Dihub#bib0345)[69,](https://www.sciencedirect.com/science/article/pii/S1529943018301669?via%3Dihub#bib0350)[70](https://www.sciencedirect.com/science/article/pii/S1529943018301669?via%3Dihub#bib0355)} Optimization of modifiable patient factors before spinal fusion probably represents a cost-effective way to improve the chance of fusion success. A biologically plausible and modifiable exposure that has not been studied in spinal fusion is [opioid](https://www.sciencedirect.com/topics/medicine-and-dentistry/opioid) use. Our study, which uses a rabbit posterolateral spinal fusion model, is the first to investigate the effect of opioids on the healing of spinal fusion. We found that the presence of systemic opioids in the pre- and postoperative periods negatively affects the process of spinal fusion healing. Fusion mass in animals with opioid exposure had fewer and widely spaced [trabeculae](https://www.sciencedirect.com/topics/medicine-and-dentistry/trabecula) o[n microCT](https://www.sciencedirect.com/topics/medicine-and-dentistry/x-ray-microtomography) analysis. Additionally, there was a delay in the maturation of woven bone on histologic analysis in the opioid group. These findings indicate a less mature and inferior quality fusion mass because of opioids.

Fentanyl is a Schedule II controlled substance with a predominant mu-opioid receptor action like other widely prescribed opioids, such as **hydrocodone**, [oxycodone,](https://www.sciencedirect.com/topics/medicine-and-dentistry/oxycodone) an[d hydromorphone.](https://www.sciencedirect.com/topics/medicine-and-dentistry/hydromorphone)^{[71](https://www.sciencedirect.com/science/article/pii/S1529943018301669?via%3Dihub#bib0360)} Our protocol consisted of 4 weeks' preoperative and 6 weeks' postoperative opioid exposures. We have also confirmed adequate levels of systemic fentanyl at two different time points in the animals in the opioid group. Therefore, opioid administration in our study group closely resembles real-life clinical opioid use and supports the validity of our analysis.

Assessment of fusion on manual [palpation,](https://www.sciencedirect.com/topics/medicine-and-dentistry/palpation) plain [radiographs,](https://www.sciencedirect.com/topics/medicine-and-dentistry/radiography) and microCT did not reveal a significant difference between the opioid and the control groups. Three-dimensional volumetric analysis on microCT revealed a smaller mean fusion mass in the opioid group than in the control group, although

not statistically significant. The mean number of trabeculae per unit length of fusion mass was significantly lower in the opioid group than in the control group. Accordingly, the mean separation between the trabeculae was significantly higher in the opioid group fusion mass. These findings suggest a less dense trabecular network of the newly formed bone. Whereas new bone formation was seen in both the control and the opioid groups on histologic analysis, remodeling and maturation of woven bone were delayed in the opioid group. In the control group, there was an organization of matrix with incorporation of [osteocytes](https://www.sciencedirect.com/topics/medicine-and-dentistry/osteocyte) and formation of mature marrow elements. These changes are consistent with the expected process of healing in rabbit posterolateral spinal fusion with autograft at 6 weeks.^{[52](https://www.sciencedirect.com/science/article/pii/S1529943018301669?via%3Dihub#bib0265)} In the opioid group, there was woven bone formation with no lamellar organization and no appearance of marrow elements. Findings on microCT corroborate with the histologic findings of relatively immature and less dense trabeculae of the fusion mass in the opioid group. Additionally, intact processes of initial fusion healing (woven bone) could be the reason for no appreciable difference in radiographic fusion between our study groups.

Prior research has demonstrated [opioid receptors](https://www.sciencedirect.com/topics/medicine-and-dentistry/opioid-receptor) (mu, delta, and kappa) on human osteoblast-like cell [lines](https://www.sciencedirect.com/topics/medicine-and-dentistry/cell-culture) [\[30\].](https://www.sciencedirect.com/science/article/pii/S1529943018301669?via%3Dihub#bib0155) [Osteocalcin,](https://www.sciencedirect.com/topics/medicine-and-dentistry/osteocalcin) which is a marker of [osteoblast](https://www.sciencedirect.com/topics/medicine-and-dentistry/osteoblast) activity, has been shown to be reduced significantly by opioids.^{[30,](https://www.sciencedirect.com/science/article/pii/S1529943018301669?via%3Dihub#bib0155)[31,](https://www.sciencedirect.com/science/article/pii/S1529943018301669?via%3Dihub#bib0160)[32](https://www.sciencedirect.com/science/article/pii/S1529943018301669?via%3Dihub#bib0165)} Previously, a rat femur fracture model was used to study the effect of opioids on bone healing. The authors found decrease[d callus](https://www.sciencedirect.com/topics/medicine-and-dentistry/callus) strength at 8 weeks in rats exposed to morphine postoperatively compared with control. Also, callus maturation and remodeling was delayed from the 4- to 8-week time point in the morphine group.^{[48](https://www.sciencedirect.com/science/article/pii/S1529943018301669?via%3Dihub#bib0245)} Abundant preclinical and clinical data show that chronic opioid use inhibits functioning of the hypothalamic-pituitary-gonadal axis, resulting in hypogonadism and **[osteoporosis.](https://www.sciencedirect.com/topics/medicine-and-dentistry/osteoporosis)**^{[31,](https://www.sciencedirect.com/science/article/pii/S1529943018301669?via%3Dihub#bib0160)[32,](https://www.sciencedirect.com/science/article/pii/S1529943018301669?via%3Dihub#bib0165)[33,](https://www.sciencedirect.com/science/article/pii/S1529943018301669?via%3Dihub#bib0170)[34,](https://www.sciencedirect.com/science/article/pii/S1529943018301669?via%3Dihub#bib0175)[35,](https://www.sciencedirect.com/science/article/pii/S1529943018301669?via%3Dihub#bib0180)[36,](https://www.sciencedirect.com/science/article/pii/S1529943018301669?via%3Dihub#bib0185)[37,](https://www.sciencedirect.com/science/article/pii/S1529943018301669?via%3Dihub#bib0190)[38,](https://www.sciencedirect.com/science/article/pii/S1529943018301669?via%3Dihub#bib0195)[39,](https://www.sciencedirect.com/science/article/pii/S1529943018301669?via%3Dihub#bib0200)[40,](https://www.sciencedirect.com/science/article/pii/S1529943018301669?via%3Dihub#bib0205)[41,](https://www.sciencedirect.com/science/article/pii/S1529943018301669?via%3Dihub#bib0210)[42,](https://www.sciencedirect.com/science/article/pii/S1529943018301669?via%3Dihub#bib0215)[43,](https://www.sciencedirect.com/science/article/pii/S1529943018301669?via%3Dihub#bib0220)[44,](https://www.sciencedirect.com/science/article/pii/S1529943018301669?via%3Dihub#bib0225)[45,](https://www.sciencedirect.com/science/article/pii/S1529943018301669?via%3Dihub#bib0230)[46,](https://www.sciencedirect.com/science/article/pii/S1529943018301669?via%3Dihub#bib0235)[47](https://www.sciencedirect.com/science/article/pii/S1529943018301669?via%3Dihub#bib0240)</sub> Not only does osteoporosis increase} the risk of fracture but also it is an important risk factor for pseudoarthrosis after spinal fusion.^{[72,](https://www.sciencedirect.com/science/article/pii/S1529943018301669?via%3Dihub#bib0365)[73,](https://www.sciencedirect.com/science/article/pii/S1529943018301669?via%3Dihub#bib0370)[74](https://www.sciencedirect.com/science/article/pii/S1529943018301669?via%3Dihub#bib0375)} Therefore, there is a scientific rationale to incriminate opioids as a risk factor for poor fusion healing, but there is a need for more evidence. We believe our findings are consistent with the previously investigated role of opioids in bone healing and lay the foundation for further research. If conclusively proven, our findings will have important implications in the clinical setting. A negative effect of opioids on fusion remodeling can be counterproductive to augmentation of fusion by instrumentation, interbody cages, and biologics. As remodeling of fusion is an ongoing process, opioid use can affect final maturation and strength of fusion despite no obvious effect on the radiographic evidence of fusion.

We report our results with limitations. The present study uses a preclinical spinal fusion model and findings from an animal model may not necessarily translate to clinical scenarios directly. However, the rabbit posterolateral spinal fusion model has been validated to closely resemble healing of spinal fusion in humans.^{[49,](https://www.sciencedirect.com/science/article/pii/S1529943018301669?via%3Dihub#bib0250)[50,](https://www.sciencedirect.com/science/article/pii/S1529943018301669?via%3Dihub#bib0255)[51,](https://www.sciencedirect.com/science/article/pii/S1529943018301669?via%3Dihub#bib0260)[52](https://www.sciencedirect.com/science/article/pii/S1529943018301669?via%3Dihub#bib0265)} Additionally, isolating the effect of opioids in clinical studies will be particularly difficult, given the numerous confounding medical and surgical variables affecting fusion, highlighting the importance of evidence from animal models. We did not explore the underlying [cellular mechanisms](https://www.sciencedirect.com/topics/medicine-and-dentistry/cellular-mechanism) (osteoblast, [osteoclast,](https://www.sciencedirect.com/topics/medicine-and-dentistry/osteoclast) and osteocyte functions[, growth factors](https://www.sciencedirect.com/topics/medicine-and-dentistry/growth-factor) and signaling, gene expression, etc.) that could be responsible for our findings. We have not performed biomechanical testing to quantify the strength of fusion. We have studied a single dose and duration of fentanyl in the opioid group and are unable to comment on the possibility of a dose-duration response of opioids. Lastly, we have not studied the temporal process of fusion. It may be possible that fusion catches up over extended followup; however, even knowledge of delay in healing will be important as opioid use is potentially modifiable. Also, in the presence of other patient risk factors such as smoking[, diabetes,](https://www.sciencedirect.com/topics/medicine-and-dentistry/diabetes) and osteoporosis, the additive risk of opioid use can be significant. Despite these limitations, ours is the first

[in vivo](https://www.sciencedirect.com/topics/medicine-and-dentistry/in-vivo) study exploring the effect of opioids on healing of spinal fusion and provides avenues for further research.

In conclusion, our findings raise concern, albeit preliminary, that opioid use delays the healing of spinal fusion. Additional preclinical and clinical studies will be required to confirm our initial findings. In addition to addressing our current limitations, future research may benefit from investigating the influence of opioid type, dose, and duration. Opioid formulations with less potent mu-receptor action (buprenorphine) or dual mechanism (tapentadol) have less impact on bone than potent mu-receptor opioids such as morphine, fentanyl, and hydrocodone.^{[33,](https://www.sciencedirect.com/science/article/pii/S1529943018301669?via%3Dihub#bib0170)[42](https://www.sciencedirect.com/science/article/pii/S1529943018301669?via%3Dihub#bib0215)} Whether a preoperative opioid "washout" period or delaying the use of opioids postoperatively is beneficial are questions that will be crucial to answer. Extensive research on the effect of NSAIDs on spinal fusion has led to widespread changes in practice patterns relating to its use.^{[29](https://www.sciencedirect.com/science/article/pii/S1529943018301669?via%3Dihub#bib0150)} The knowledge of such an effect caused by opioids will be important not only for spine surgeons but also for patients undergoing spinal fusion. A higher risk of delayed or suboptimal healing of fusion and the need for revision surgery have the potential to add significant [morbidity](https://www.sciencedirect.com/topics/medicine-and-dentistry/morbidity) an[d health-care costs.](https://www.sciencedirect.com/topics/medicine-and-dentistry/health-care-cost)

Acknowledgments

The authors thank Dr Dondrae Coble, Lori Mattox, Liz Powers (animal protocols and surgery), and Alan Flechtner (histology slide preparation) at the College of Veterinary Medicine, Ohio State University, for their assistance, and also the Pharmacoanalytic Shared Resource (PhASR) at The Ohio State University Comprehensive Cancer Center (OSUCCC—James) for developing and executing the protocol for the measurement of serum fentanyl levels.'

Supplementary material

The following is the supplementary data to this article:

<https://ars.els-cdn.com/content/image/1-s2.0-S1529943018301669-mmc1.docx>

References

R.A. Deyo, M. Von Korff, D. Duhrkoop **Opioids for low back pain** BMJ, 350 (2015), p. g6380

- B.I. Martin, J.A. Turner, S.K. Mirza, M.J. Lee, B.A. Comstock, R.A. Deyo **Trends in health care expenditures, utilization, and health status among US adults with spine problems, 1997–2006** Spine, 34 (2009), pp. 2077-2084
- F.M. Phillips, P.J. Slosar, J.A. Youssef, G. Andersson, F. Papatheofanis **Lumbar spine fusion for chronic low back pain due to degenerative disc disease: a systematic review** Spine, 38 (2013), pp. E409-E422
- F.M. Kovacs, G. Urrútia, J.D. Alarcón **Surgery versus conservative treatment for symptomatic lumbar spinal stenosis: a systematic review of randomized controlled trials** Spine, 36 (2011), pp. E1335-E1351
- J.N. Weinstein, J.D. Lurie, T.D. Tosteson, Zhao W., E.A. Blood, A.N. Tosteson, *et al.* **Surgical compared with nonoperative treatment for lumbar degenerative spondylolisthesis. Four-year results in the Spine Patient Outcomes Research Trial (SPORT) randomized and observational cohorts** J Bone Joint Surg Am, 91 (2009), pp. 1295-1304
- J.N. Weinstein, T.D. Tosteson, J.D. Lurie, A. Tosteson, E. Blood, H. Herkowitz, *et al.* **Surgical versus nonoperative treatment for lumbar spinal stenosis four-year results of the Spine Patient Outcomes Research Trial** Spine, 35 (2010), pp. 1329-1338
- S.D. Glassman, D.W. Polly, C.M. Bono, K. Burkus, J.R. Dimar **Outcome of lumbar arthrodesis in patients sixty-five years of age or older** J Bone Joint Surg Am, 91 (2009), pp. 783-790
- K.T. Kim, S.H. Lee, Y.H. Lee, S.C. Bae, K.S. Suk **Clinical outcomes of 3 fusion methods through the posterior approach in the lumbar spine** Spine, 31 (2006), pp. 1351-1357
- T. Amundsen, H. Weber, H.J. Nordal, B. Magnaes, M. Abdelnoor, F. Lilleâs **Lumbar spinal stenosis: conservative or surgical management? A prospective 10-year study** Spine, 25 (2000), pp. 1424- 1436
- H.N. Herkowitz, L.T. Kurz **Degenerative lumbar spondylolisthesis with spinal stenosis. A prospective study comparing decompression with decompression and intertransverse process arthrodesis** J Bone Joint Surg Am, 73 (1991), pp. 802-808
- M.S. Walid, L. Hyer, M. Ajjan, A.C. Barth, J.S. Robinson Jr **Prevalence of opioid dependence in spine surgery patients and correlation with length of stay** J Opioid Manag, 3 (2007), pp. 127-128 30-2
- S.J. Armaghani, D.S. Lee, J.E. Bible, K.R. Archer, D.N. Shau, H. Kay, *et al.* **Preoperative narcotic use and its relation to depression and anxiety in patients undergoing spine surgery** Spine, 38 (2013), pp. 2196-2200
- S. Armaghani, D. Lee, J. Bible, K.R. Archer, D.N. Shau, H. Kay, *et al.* **Preoperative opioid use and its association with perioperative opioid demand and postoperative opioid independence in patients undergoing spine surgery** Spine, 39 (2014), pp. E1524-E1530
- J. Connolly 3rd, Z. Javed, M.A. Raji, W. Chan, Y.F. Kuo, J. Baillargeon **Predictors of long term opioid use following lumbar fusion surgery** Spine, 42 (2017), pp. 1405-1411
- F. Galimberti, D. Lubelski, A.T. Healy, Wang T., K.G. Abdullah, A.S. Nowacki, *et al.* **A systematic review of lumbar fusion rates with and without the use of rhBMP-2** Spine, 40 (2015), pp. 1132-1139
- A.P. Lloyd **Counting the cost of failed spinal fusion for relief of low back pain: does primary fusion with bone morphogenetic protein make economic sense from a primary payer perspective?** Clin Spine Surg, 30 (2017), pp. E720-E724
- S.P. Suh, Y.H. Jo, H.W. Jeong, W.R. Choi, Kang C.N. **Outcomes of revision surgery following instrumented posterolateral fusion in degenerative lumbar spinal stenosis: a comparative analysis between pseudarthrosis and adjacent segment disease** Asian Spine J, 11 (2017), pp. 463-471
- R.K. Owens, M. Djurasovic, C.H. Crawford, S.D. Glassman, J.R. Dimar 2nd, L.Y. Carreon **Impact of surgical approach on clinical outcomes in the treatment of lumbar pseudarthrosis** Glob Spine J, 6 (2016), pp. 786-791
- M.B. Kornblum, J.S. Fischgrund, H.N. Herkowitz, D.A. Abraham, D.L. Berkower, J.S. Ditkoff **Degenerative lumbar spondylolisthesis with spinal stenosis: a prospective long-term study comparing fusion and pseudarthrosis** Spine, 29 (2004), pp. 726-733 discussion: 733–4
- F.M. Phillips, G. Carlson, S.E. Emery, H.H. Bohlman **Anterior cervical pseudarthrosis. Natural history and treatment** Spine, 22 (1997), pp. 1585-1589
- M.J. Bolesta, G.R. Rechtine 2nd, A.M. Chrin **One- and two-level anterior cervical discectomy and fusion: the effect of plate fixation** Spine J, 2 (2002), pp. 197-203
- A.S. Hilibrand, M.A. Fye, S.E. Emery, M.A. Palumbo, H.H. Bohlman **Impact of smoking on the outcome of anterior cervical arthrodesis with interbody or strut-grafting** J Bone Joint Surg Am, 83 (2001), pp. 668-673
- D. Lau, D. Chou, J.E. Ziewacz, P.V. Mummaneni **The effects of smoking on perioperative outcomes and pseudarthrosis following anterior cervical corpectomy: clinical article** J Neurosurg Spine, 21 (2014), pp. 547-558
- Long J., S. Lewis, T. Kuklo, Zhu Y., K.D. Riew **The effect of cyclooxygenase-2 inhibitors on spinal fusion** J Bone Joint Surg Am, 84A (2002), pp. 1763-1768
- J.S. Fischgrund, M. Mackay, H.N. Herkowitz, R. Brower, D.M. Montgomery, L.T. Kurz **1997 Volvo Award winner in clinical studies. Degenerative lumbar spondylolisthesis with spinal stenosis: a prospective, randomized study comparing decompressive laminectomy and arthrodesis with and without spinal instrumentation** Spine, 22 (1997), pp. 2807-2812
- P. Fritzell, O. Hägg, P. Wessberg, A. Nordwall, Swedish Lumbar Spine Study Group **Chronic low back pain and fusion: a comparison of three surgical techniques: a prospective multicenter randomized study from the Swedish lumbar spine study group** Spine, 27 (2002), pp. 1131-1141
- M. Kurd, S. Cohick, A. Park, K. Ahmadinia, J. Lee, An H. **Fusion in degenerative spondylolisthesis: comparison of osteoconductive and osteoinductive bone graft substitutes** Eur Spine J, 24 (2015), pp. 1066-1073
- M. Miyazaki, H. Tsumura, Wang J.C., A. Alanay **An update on bone substitutes for spinal fusion** Eur Spine J, 18 (2009), pp. 783-799
- A. Sivaganesan, S. Chotai, G. White-Dzuro, M.J. McGirt, C.J. Devin **The effect of NSAIDs on spinal fusion: a cross-disciplinary review of biochemical, animal, and human studies** Eur Spine J, 26 (2017), pp. 2719-2728
- J.L. Pérez-Castrillón, J.M. Olmos, J.J. Gómez, A. Barrallo, J.A. Riancho, L. Perera, *et al.* **Expression of opioid receptors in osteoblast-like MG-63 cells, and effects of different opioid agonists on alkaline phosphatase and osteocalcin secretion by these cells** Neuroendocrinology, 72 (2000), pp. 187-194
- H. Rico, C. Costales, J.A. Cabranes, M. Escudero **Lower serum osteocalcin levels in pregnant drug users and their newborns at the time of delivery** Obstet Gynecol, 75 (1990), pp. 998-1000
- H. Rosen, Z. Bar-Shavit **Dual role of osteoblastic proenkephalin derived peptides in skeletal tissues** J Cell Biochem, 55 (1994), pp. 334-339
- F. Coluzzi, J. Pergolizzi, R.B. Raffa, C. Mattia **The unsolved case of "bone-impairing analgesics": the endocrine effects of opioids on bone metabolism** Ther Clin Risk Manag, 11 (2015), pp. 515-523
- R. Vellucci, C. Mattia, L. Celidonio, R.D. Mediati **Implications of analgesics use in osteoporotic-related pain treatment: focus on opioids** Clin Cases Miner Bone Metab, 13 (2016), pp. 89-92
- L.A. Fraser, D. Morrison, P. Morley-Forster, T.L. Paul, S. Tokmakejian, R. Larry Nicholson, *et al.* **Oral opioids for chronic non-cancer pain: higher prevalence of hypogonadism in men than in women** Exp Clin Endocrinol Diabetes, 117 (2009), pp. 38-43
- N. Katz, N.A. Mazer **The impact of opioids on the endocrine system** Clin J Pain, 25 (2009), pp. 170-175
- A. Rajagopal, R. Vassilopoulou-Sellin, J.L. Palmer, G. Kaur, E. Bruera **Symptomatic hypogonadism in male survivors of cancer with chronic exposure to opioids** Cancer, 100 (2004), pp. 851-858
- A. Grey, K. Rix-Trott, A. Horne, G. Gamble, M. Bolland, I.R. Reid **Decreased bone density in men on methadone maintenance therapy** Addiction, 106 (2011), pp. 349-354
- Guo Z., P. Wills, M. Viitanen, J. Fastbom, B. Winblad **Cognitive impairment, drug use, and the risk of hip fracture in persons over 75 years old: a community-based prospective study** Am J Epidemiol, 148 (1998), pp. 887-892
- H.S. Smith, J.A. Elliott **Opioid-induced androgen deficiency (OPIAD)** Pain Physician, 15 (3 Suppl.) (2012), pp. SE145-SE156
- J.A. Elliott, E. Horton, E.E. Fibuch **The endocrine effects of long-term oral opioid therapy: a case report and review of the literature** J Opioid Manag, 7 (2011), pp. 145-154
- V. Boshra **Evaluation of osteoporosis risk associated with chronic use of morphine, fentanyl and tramadol in adult female rats** Curr Drug Saf, 6 (2011), pp. 159-163
- R.I. Shorr, M.R. Griffin, J.R. Daugherty, W.A. Ray **Opioid analgesics and the risk of hip fracture in the elderly: codeine and propoxyphene** J Gerontol, 47 (1992), pp. M111-1115
- P. Vestergaard, L. Rejnmark, L. Mosekilde **Fracture risk associated with the use of morphine and opiates** J Intern Med, 260 (2006), pp. 76-87
- M.J. Brennan **The effect of opioid therapy on endocrine function** Am J Med, 126 (3 Suppl. 1) (2013), pp. S12-S18
- H.W. Daniell, R. Lentz, N.A. Mazer **Open-label pilot study of testosterone patch therapy in men with opioid-induced androgen deficiency** J Pain, 7 (2006), pp. 200-210
- J. Chrastil, C. Sampson, K.B. Jones, T.F. Higgins **Evaluating the affect and reversibility of opioid-induced androgen deficiency in an orthopaedic animal fracture model** Clin Orthop Relat Res, 472 (2014), pp. 1964-1971
- J. Chrastil, C. Sampson, K.B. Jones, T.F. Higgins **Postoperative opioid administration inhibits bone healing in an animal model** Clin Orthop Relat Res, 471 (2013), pp. 4076-4081
- S.S. Virk, D. Coble, A.L. Bertone, H.H. Hussein, S.N. Khan **Experimental design and surgical approach to create a spinal fusion model in a New Zealand white rabbit (***Oryctolagus cuniculus***)** J Invest Surg, 30 (2017), pp. 226-234
- A.M. Riordan, R. Rangarajan, J.W. Balts, W.K. Hsu, P.A. Anderson **Reliability of the rabbit postero-lateral spinal fusion model: a meta-analysis** J Orthop Res, 31 (2013), pp. 1261-1269
- J.H. Ghodasra, E.L. Daley, E.L. Hsu, W.K. Hsu **Factors influencing arthrodesis rates in a rabbit posterolateral spine model with iliac crest autograft** Eur Spine J, 23 (2014), pp. 426-434
- S.D. Boden, J.H. Schimandle, W.C. Hutton **An experimental lumbar intertransverse process spinal fusion model. Radiographic, histologic, and biomechanical healing characteristics** Spine, 20 (1995), pp. 412-420
- P.L. Foley, A.L. Henderson, E.A. Bissonette, G.R. Wimer, S.H. Feldman **Evaluation of fentanyl transdermal patches in rabbits: blood concentrations and physiologic response** Comp Med, 51 (2001), pp. 239-244
- G. Cinotti, A.M. Patti, A. Vulcano, C. Della Rocca, G. Polveroni, G. Giannicola, *et al.* **Experimental posterolateral spinal fusion with porous ceramics and mesenchymal stem cells** J Bone Joint Surg Br, 86 (2004), pp. 135-142 Erratum in: J Bone Joint Surg Br. 2004 May;86(4):622
- L.J. Curylo, B. Johnstone, C.A. Petersilge, J.A. Janicki, J.U. Yoo **Augmentation of spinal arthrodesis with autologous bone marrow in a rabbit posterolateral spine fusion model** Spine, 24 (1999), pp. 434-438 discussion: 438–9
- B. Leszczyński, J. Skrzat, M. Kozerska, A. Wróbel, J. Walocha **Three dimensional visualisation and morphometry of bone samples studied in microcomputed tomography (micro-CT)** Folia Morphol (Warsz), 73 (2014), pp. 422-428
- A.J. Burghardt, T.M. Link, S. Majumdar **High-resolution computed tomography for clinical imaging of bone microarchitecture** Clin Orthop Relat Res, 469 (2011), pp. 2179-2193
- M.L. Bouxsein, S.K. Boyd, B.A. Christiansen, R.E. Guldberg, K.J. Jepsen, R. Müller **Guidelines for assessment of bone microstructure in rodents using micro-computed tomography** J Bone Miner Res, 25 (2010), pp. 1468-1486
- F. Particelli, L. Mecozzi, A. Beraudi, M. Montesi, F. Baruffaldi, M. Viceconti **A comparison between micro-CT and histology for the evaluation of cortical bone: effect of polymethylmethacrylate embedding on structural parameters** J Microsc, 245 (2012), pp. 302-310
- K. Verdelis, L. Lukashova, E. Atti, P. Mayer-Kuckuk, M.G. Peterson, S. Tetradis, *et al.* **MicroCT morphometry analysis of mouse cancellous bone: intra-and inter-system reproducibility** Bone, 49 (2011), pp. 580-587
- J.T. Hsu, Chen Y.J., J.T. Ho, Huang H.L., Wang S.P., Cheng F.C., *et al.* **A comparison of micro-CT and dental CT in assessing cortical bone morphology and trabecular bone microarchitecture** PLoS ONE, 9 (2014) e107545
- J.T. Hsu, Wang S.P., Huang H.L., Chen Y.J., Wu J., M.T. Tsai **The assessment of trabecular bone parameters and cortical bone strength: a comparison of micro-CT and dental cone-beam CT** J Biomech, 46 (2013), pp. 2611-2618
- W.K. Hsu, C.L. Goldstein, M.F. Shamji, S.K. Cho, P.M. Arnold, M.G. Fehlings, *et al.* **Novel osteobiologics and biomaterials in the treatment of spinal disorders** Neurosurgery, 80 (3S) (2017), pp. S100- S107
- P.R. Dagostino, R.G. Whitmore, G.A. Smith, M.G. Maltenfort, J.K. Ratliff **Impact of bone morphogenetic proteins on frequency of revision surgery, use of autograft bone, and total hospital charges in surgery for lumbar degenerative disease: review of the Nationwide Inpatient Sample from 2002 to 2008** Spine J, 14 (2014), pp. 20-30
- P.K. Louie, H. Hassanzadeh, K. Singh **Epidemiologic trends in the utilization, demographics, and cost of bone morphogenetic protein in spinal fusions** Curr Rev Musculoskelet Med, 7 (2014), pp. 177- 181
- K.S. Cahill, Chi J.H., M.W. Groff, K. McGuire, C.C. Afendulis, E.B. Claus **Outcomes for single-level lumbar fusion: the role of bone morphogenetic protein** Spine, 36 (2011), pp. 2354-2362
- N.E. Epstein **Iliac crest autograft versus alternative constructs for anterior cervical spine surgery: Pros, cons, and costs** Surg Neurol Int, 3 (Suppl. 3) (2012), pp. S143-S156
- N.E. Epstein, G. Schwall, T. Reillly, T. Insinna, A. Bahnken, D.C. Hood **Surgeon choices, and the choice of surgeons, affect total hospital charges for single-level anterior cervical surgery** Spine, 36 (2011), pp. 905-909
- K. Singh, S.V. Nandyala, A. Marquez-Lara, S.J. Fineberg, M. Oglesby, M.A. Pelton, *et al.* **A perioperative cost analysis comparing single-level minimally invasive and open transforaminal lumbar interbody fusion** Spine J, 14 (2014), pp. 1694-1701
- R.A. Deyo, S.K. Mirza, B.I. Martin, W. Kreuter, D.C. Goodman, J.G. Jarvik **Trends, major medical complications, and charges associated with surgery for lumbar spinal stenosis in older adults** JAMA, 303 (2010), pp. 1259-1265
- C.R. Chapman, D.L. Lipschitz, M.S. Angst, R. Chou, R.C. Denisco, G.W. Donaldson, *et al.* **Opioid pharmacotherapy for chronic non-cancer pain in the United States: a research guideline for developing an evidence-base** J Pain, 11 (2010), pp. 807-829
- N.M. Raizman, J.R. O'Brien, K.L. Poehling-Monaghan, Yu W.D. **Pseudarthrosis of the spine** J Am Acad Orthop Surg, 17 (2009), pp. 494-503
- R.K. Snider, N.K. Krumwiede, L.J. Snider, J.M. Jurist, R.A. Lew, J.N. Katz **Factors affecting lumbar spinal fusion** J Spinal Disord, 12 (1999), pp. 107-114
- T.L. Halvorson, L.A. Kelley, K.A. Thomas, T.S. Whitecloud 3rd, S.D. Cook **Effects of bone mineral density on pedicle screw fixation** Spine, 19 (1994), pp. 2415-2420